

Wavelets based Algorithm for the Evaluation of Enhanced Liver Areas

Matheus Alvarez^{*a}, Diana Rodrigues de Pina^b, Guilherme Giacomini^a, Fernando Gomes Romeiro^c, Sérgio Barbosa Duarte^d, Seizo Yamashita^b, José Ricardo de Arruda Miranda^a.

^aDept of Physics and Biophysics, Botucatu Biosciences Institute, Univ Estadual Paulista UNESP, Distrito de Rubião Junior S/N, Botucatu, São Paulo, Brazil 18618-000.

^bDept of Tropical Diseases and Imaging Diagnoses, Botucatu Medical School, Univ Estadual Paulista UNESP, Distrito de Rubião Junior S/N, Botucatu, São Paulo, Brazil 18618-000.

^cDept of Clinical Medicine, Botucatu Medical School, Univ Estadual Paulista UNESP, Distrito de Rubião Junior S/N, Botucatu, São Paulo, Brazil 18618-000.

^dBrazilian Centre of Research in Physics - CBPF/MCT, Rio de Janeiro, Rio de Janeiro, Brazil 22290-180.

ABSTRACT

Hepatocellular carcinoma (HCC) is a primary tumor of the liver. After local therapies, the tumor evaluation is based on the mRECIST criteria, which involves the measurement of the maximum diameter of the viable lesion. This paper describes a computed methodology to measure through the contrasted area of the lesions the maximum diameter of the tumor by a computational algorithm. 63 computed tomography (CT) slices from 23 patients were assessed. Non-contrasted liver and HCC typical nodules were evaluated, and a virtual phantom was developed for this purpose. Optimization of the algorithm detection and quantification was made using the virtual phantom. After that, we compared the algorithm findings of maximum diameter of the target lesions against radiologist measures. Computed results of the maximum diameter are in good agreement with the results obtained by radiologist evaluation, indicating that the algorithm was able to detect properly the tumor limits. A comparison of the estimated maximum diameter by radiologist versus the algorithm revealed differences on the order of 0.25 cm for large-sized tumors (diameter > 5 cm), whereas agreement lesser than 1.0cm was found for small-sized tumors. Differences between algorithm and radiologist measures were accurate for small-sized tumors with a trend to a small increase for tumors greater than 5 cm. Therefore, traditional methods for measuring lesion diameter should be complemented with non-subjective measurement methods, which would allow a more correct evaluation of the contrast-enhanced areas of HCC according to the mRECIST criteria.

Keywords: HCC, medical image segmentation, liver, medical imaging, computed tomography, image processing.

1. INTRODUCTION

Hepatocellular carcinoma (HCC) is the fifth most common cancer in men and the seventh most common in women [1]. Its incidence is highest in regions where hepatitis B virus is endemic [1]. In the United States, deaths caused by hepatitis C virus (HCV)-related HCC are rapidly rising. In the past two decades, the incidence of HCC in the United States has tripled, but the 5-year survival rate has remained below 12% [2]. The greatest proportional increase in cases of HCC has been seen among Hispanics and whites between 45 and 60 years old [2].

In general, HCC diagnosis is based on noninvasive imaging tests [3-4]. In patients with cirrhosis and a focal hepatic lesion ≥ 2 cm, the diagnosis may be confidently established on the basis of typical imaging features showing areas of arterial enhancement and regions promptly “washed out” (fainter than the liver tissue) in the venous or delayed phase of four-phase multidetector computed tomography (CT) exam (where the four phases are unenhanced, arterial, venous, and delayed) [3, 5].

Orthotopic liver transplantation (OLT) is the recommended treatment when the tumor is within specific criteria, that based on the tumor maximum diameters and the absence of tumor spread outside the liver [3]. Previous studies support the effectiveness of OLT in patients meeting the Milan criteria adopted by the United Network for Organ Sharing (UNOS) [4-5]. The Milan criteria states that orthotopic liver transplantation is recommended only if the patient have a solitary HCC nodule with a diameter ≤ 5 cm or no more than 3 nodules with diameters ≤ 3 cm [5-6].

When any kind of local therapy is used in order to reduce the tumor size, the HCC nodules are evaluated according to the modified Response Evaluation Criteria in Solid Tumors (mRECIST), which require that only well-delineated, arterially enhanced lesions could be selected as viable tumor tissue [7]. The viable tumor is measured on images from computed tomography (CT) or magnetic resonance imaging (MRI) obtained in the arterial phase, with highest distinction between the viable vascularized tumor nodule and necrotic tissue (non enhanced region) [8-11]. The longest diameter of the viable tumor should be carefully assessed on the CT or MRI exam, because it can change the decision of which treatment will be further indicated to each patient [7]. The measurement of the viable tumor diameter should not include any major intervening areas of necrosis [7]. However, large nodules and/or tumors previously submitted to local therapies are often filled by necrotic areas, making difficult to calculate the viable area of these tumors [8].

Before a curative treatment, many patients with HCC receive non-curative therapies in order to achieve the best survival rates, and one of the most used of them is the transarterial chemoembolization (TACE). This kind of treatment consists of infusions of a chemotherapeutic agent through the vessel that is the responsible by the tumor nutrition [9]. As soon as the infusion is finished, the vessel is closed in order to isolate the chemotherapeutic agent within the tumor [9]. As a result, it causes a local destruction of the initial lesion, which can be seen as a necrotic area within the tumor.

The TACE efficacy can be measured by the decrease of the target lesion, and when the tumor has enough reduction. The patients can be considered at low disease stage, allowing them to receive OLT as a curative treatment [6]. However, there are some difficult to distinguish between patients which are good candidates to OLT and those still needing to receive other sessions of TACE or another therapy, taking only into account a single measure of the maximum tumor diameter. Other criterion, as the World Health Organization (WHO) criterion is based on the sum of bidimensional perpendicular products. Another one is the RECIST criterion which is based on the unidimensional quantity, the sum of the longest found diameters. Both criteria were designed for the evaluation of cytotoxic agents and not for local therapies. TACE induces tumor necrosis with or without changes in tumor size [13]. Because of this, the WHO and RECIST criteria have been considered as suboptimal methods for tumor response assessment in HCC patients undergoing TACE. As a result, the European Association for the Study of the Liver (EASL) and the American Association for the Study of Liver Disease (AASLD) have proposed new methods, including the concept of viable enhancing lesion modifying WHO (EASL) and RECIST (mRECIST) criteria, respectively [8]. The EASL and mRECIST criteria resulted in a higher objective response rate and provided more reliable prognostic information, including survival, than conventional WHO and RECIST criteria. So, the measurements of the viable areas of HCC nodules are now the best way to access the TACE efficiency [9].

In this work, we measured the maximum diameter of the viable HCC by a computed algorithm in patient after TACE. For this purpose, an algorithm based on the discrete wavelet transform (WT) was developed to quantify the enhanced areas of the liver on CT images using a non subjective way.

2. METHODOLOGY

2.1 CT Data Sample

The CT data for this study comprises 23 enhanced high-resolution abdomen CT exams offered by the Clinical Hospital of Botucatu Medical School. These exams included CT scans performed after transarterial chemoembolization of 23 patients who had not been treated by another kind of therapy. The hospital radiologist selected 63 slices which contains at least one contrasted part of a typical HCC lesion. There were selected the slices that had the highest amount of tumoral contrast-enhanced tissue. Each CT image measured 512×512 pixels, the pixel size ranged from 0.73 to 0.89 mm, with mean pixel value 0.80 mm. The HCC maximum contrasted diameter size evaluated by an expert radiologist, with more than three years of experience, varies from 1.4 cm to 13.3 cm, central value of 4.7 cm and mean \pm standard deviation of 5.3 ± 3.0 cm.

2.2 Patients

We included patients undergoing 4-phases tomography at Botucatu Medical School, who have all of the following conditions: (i) more than 18 years old; (ii) undoubted diagnosis of cirrhotic liver and HCC superior to 1cm of diameter; (iii) at least one contrast-enhanced lesion at the arterial phase; (iv) rapid washout of the lesion during the venous phase; (v) without previous lipiodol use in HCC lesions treated through transarterial chemoembolization.

2.3 Highlighting Structures Using Wavelets

Multiscale contrast enhancement was used to highlight the tumor inside the liver. Similar to Fourier analysis, the WT corresponds to a decomposition of the functional representation of the digital image. Whereas Fourier transformation represents the signal in the frequency domain, the WT provides a spatio-frequency decomposition of the signal [10-11]. This section describes image decomposition by multiresolution analysis (MRA), which has the ability to separate the decomposition into higher frequency bands and residuals (low-frequency components). This method offers multiresolution properties and highlights the characteristics of interest in the image. By introducing a high band-pass function ψ and a low-pass scaling function ϕ , a one-dimensional (1D) signal $f(x)$ can be decomposed by MRA as:

$$f(x) = \sum_k \sum_{j=1}^J d_j(k) \cdot \psi_{j,k}(x) + \sum_k C_J(k) \cdot \phi_{J,k}(x) \quad (1)$$

where the first and second terms on the right-hand side of equation (1) represent the decomposed high- and low-frequency components of the image, respectively [12]. The wavelet coefficients $d_j(k)$ are given by the scalar products of the original image with the $\psi_{j,k}$ basis elements in the pixel position k (covering the row image) and the chosen decomposition level j . $C_J(k)$ are the scaling coefficients, and $\phi_{J,k}(x)$ are the respective scaling functions [13].

In the case of an image $f(x, y)$, for $j = 1$, 1D high-/low-pass filtering is first applied to the original image $f(x, y)$ along the horizontal direction (0°), followed by a decimation in which every odd-numbered element is removed. The 1D filtering and decimation are then applied in the vertical direction (90°). According to the combination (high-high, high-low, low-high, and low-low filtering), the output consists of four quadrants (q). The lowest-resolution quadrant corresponds to the sub-bands for the scaling coefficient $C_1(k)$. The other three quadrants with directionalities $\{0^\circ, 90^\circ, 45^\circ\}$ are the sub-bands for the wavelet coefficients $d_1(k, q)$. The process is repeated for $j = 2$ by using $C_1(k)$ in place of the original image [12].

The coefficients $d_j(k, q)$ indicate the high-frequency elements of the decomposed image at position k and quadrant q within the frequency band j , where j is usually referred to as the decomposition/ resolution level (or simply as the "level"). As the level j increases, the structural information of the image object in $d_j(k, q)$ decreases [12]. Therefore, the wavelet coefficients used for the discrete WT may be chosen according to the size of the structure that one wants to highlight in the image. Alternatively, the images may be reconstructed to improve algorithm performance via MRA [14-16].

2.4 Algorithm Optimization Method

Pixel intensities (in Hounsfield units, HU) of each slice were studied using MatLab® platform. The gray intensity levels of the pixels in regions containing enhanced and normal liver tissues were analyzed. The pixel intensity distribution in each type of tissue was fitted by Gaussians and the mean and SD determined in the slices was determined, as shown in Figure 1. The curve for normal liver tissue is depicted in part (a), contrasted liver tissue distributions in part (b), the superposition of (a) and (b) distribution is represented by the curve (c), and (d) is actual histogram extracted from the image.

A virtual phantom was developed for the algorithm optimization. The phantom was used to optimize the detection of HCC and remarking the differences from normal liver tissue as shown in the phantom image of figure 2(A).

The Gaussian distribution representing the normal tissue was used to fill a 256×512 -pixel field image as phantom background. Pixels intensities for this environment were simulated according to the distribution represented by curve-(a) in Fig. 1. A set of HCC lesions were simulated by circles with maximum diameter from 5mm to 100mm incrustated to that background. The circle areas were filled with pixels with intensity pseudorandomly generated by the Gaussian curve (b) in Fig. 1. Several algorithms and wavelets filters for segmenting and quantifying the image structures were used until reached the best results. The final algorithm and filter configuration are described in next section.

When calculating the efficiency of the algorithm, the diameters of the created circles in the liver were compared with the diameter measured by the algorithm. Circles of maximum diameters varying from 0.5cm to 14.0 cm, in steps of 0.5cm and 10 iterations each size were generated and used as input to the algorithm. This comparison is shown as a scatter plot located at figure 3. Bland-Altman Limits of Agreement (LoA) encountered were in the range of -0.32 cm and 0.31cm and an R squared equals to 0.99 for a linear fit, which is an acceptable limit of agreement.

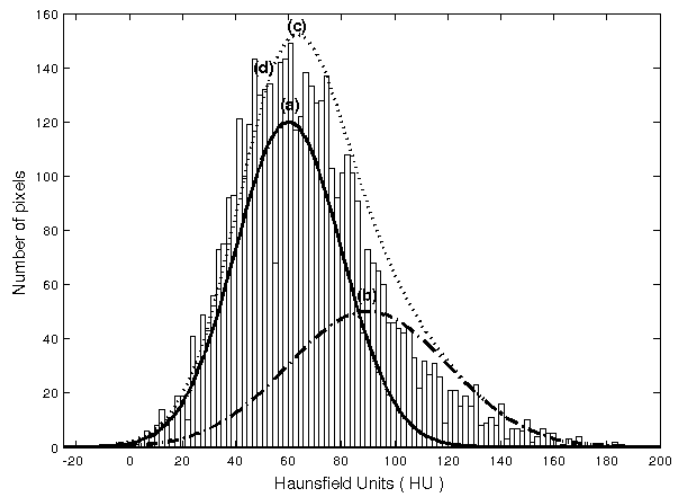

Figure 1. Distributions of pixel intensity for a real image containing normal curve-(a) and contrasted liver tissue curve-(b). the Gaussian distributions present mean value and dispersions 55 ± 10 HU for normal tissue and 90 ± 11 HU for contrasted liver tissue. The superposition of (a) and (b) distribution is represented by the curve (c), and (d) is actual histogram extracted from the image.

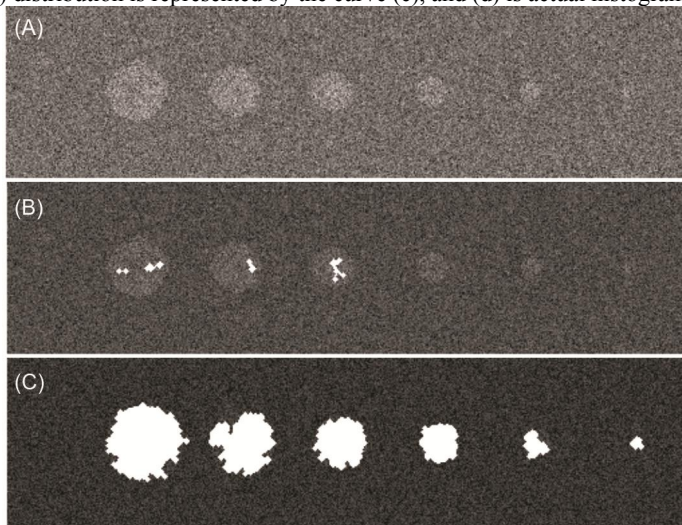

Figure 2. Virtual phantom constituted by simulated liver tissue and encrusted carcinomas (circles with diameters of 10cm, 8cm, 6cm, 4cm, 2cm and 0.5cm) in part (A). This phantom was used to optimize the algorithm performance. In (B) an illustrative example of the algorithm performance without wavelet filtering and in (C) an illustration of the algorithm performance to highlight the HCC simulated area.

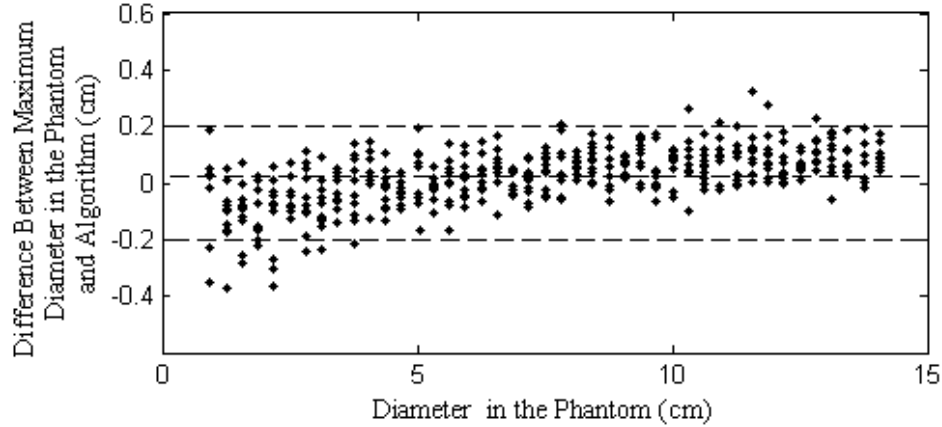

Figure 3. Scatter plot of differences between algorithm measure of maximum diameter of the masses of the phantom (figure 2), an agreement of ± 0.2 cm is clearly shown. The central line corresponds to the mean value of deviations. The upper and lower lines depict the limits of 2 SDs.

2.5 Optimized Algorithm Description

The algorithm reads the DICOM image of the slice of interest, and the operator makes a manual segmentation of the liver tissue. For this step, a non automatic process is used, because the set of analyzed CT were previously segmented in the routine service. In fact, there are several algorithms available that can semi automatically segment the liver tissue with good results [17]. Of note, HCC is highly related to other liver diseases (i.e., hepatitis, venous thrombosis, cirrhosis) that may deform the liver structure. Being so, we remark that manual segmentation of the liver tissue avoids the quantification of unwanted structures.

The discrete WT frequency bands were estimated in 1D by using equation (2) [18]:

$$\xi_s(\psi) = \frac{\xi_0(\psi)}{2^s p}, \quad (2)$$

where $\xi_s(\psi)$ is the center spatial frequency (mm^{-1}) in the scale s , p is the pixel pitch, and $\xi_0(\psi)$ is the pseudo-frequency (mm^{-1}) of the wavelet in its basic level ($\psi_{o,o}$). In this study, Daubechies 10 ($\xi_0(\psi) \cong 0.693$) [16, 19] was used as the mother wavelet in all of the procedures. This asymmetric, orthogonal wavelet has many image-processing applications and shows better qualitative results than wavelets from other families [20-27]. The frequency bands chosen to reconstruct the ROI images were determined by considering the size of the HCC lesion. Approximation coefficients above level 2 ($\cong 0.22\text{mm}$) were used to reconstruct all of the images, because such coefficients remove small-sized fluctuations (but not small-sized tumors) from the image.

The output of the previous step was binarized with a threshold of $M_{\text{NORMAL}} + \text{STD}_{\text{NORMAL}}$, as stated in equation (3),

$$B_{\text{output}}^1(x, y) = \begin{cases} 1 & \text{if } I(x, y) > M_{\text{NORMAL}} \\ 0 & \text{else} \end{cases}, \quad (3)$$

where $I(x, y)$ is the input image. After binarization, erosion (4) and dilation (5) filters were applied in the image $B_{\text{output}}^1(x, y)$:

$$B_{\text{output}}^2(x, y) = \begin{cases} 0 & \text{if } B_{\text{output}}^1(x+i-2, y+j-2) = 1 \text{ for all } i, j = 1, 2, 3 \\ 1 & \text{else} \end{cases}, \quad (4)$$

$$B_{\text{output}}^3(x, y) = \begin{cases} 1 & \text{if } B_{\text{output}}^2(x+i-2, y+j-2) = 1 \text{ for all } i, j = 1, 2, 3 \\ 0 & \text{else} \end{cases}, \quad (5)$$

In these equations, i and j are arbitrary labels for the neighbors of the pixel being analyzed. Erosion and dilation filters (when applied sequentially in an image) have the property of smoothing the objects in the binary image and removing small-sized objects produced by binarization [15, 28].

2.6 Statistical Assessment

Three equivalent groups to the measured diameter by the radiologist were used: (i) The G1, for which nodules equal or less than 3cm in HCC diameter; (ii) The G2 with nodules between 3 and 5cm in HCC diameter and (iii) The G3, where HCC diameters were above 5cm. The separation criteria were based on the limits stipulated by Barcelona Clinic Liver Cancer (BCLC) staging, in which multinodular lesions greater than 3.0 cm or unique lesions greater than 5.0cm are intermediate HCC and cannot be submitted to liver transplantation before tumor reduction [3]. Dependency was evaluated by the R-square produced by a linear fitting of computed against radiologist measures. T-student test was applied to conclude if there is statistical difference between the groups of measures and Bland-Altman plots were also used to assess the dispersion and limits of agreement between measures [29].

3. RESULTS AND DISCUSSION

The optimized algorithm was used to detect HCC in the liver of actual CT images. Figure 4 shows some examples of the algorithm performance for highlighting the HCC region. The algorithm located and dimensioned the lesion in all images with high precision. The radiologist opinion was in quite good agreement with the delimitation region of the tumor for all the data set.

Validation of the algorithm results was carried out by comparing measured diameters using the algorithm with the radiologist evaluations. Data were divided in three groups according to the maximum diameters calculated by the radiologist, as stated in the statistical assessment session. Figure 5 compares the results obtained from the algorithm computed measures with the results evaluated by the radiologist, showing the difference between the algorithm and the physician's opinions. The value of R-parameter around 0.97 was obtained for all groups. The expected linear dependency between the radiologist measures and the algorithm was observed. The T-student test did not find statistical differences between any group ($p > 0.05$). Figure 6 compares Bland-Altman LoA for the three groups. It is clear that LoA tends to increase with the size of the tumor.

Table 1 shows mean and differences obtained by the radiologist and the algorithm. The algorithm measurements presented minimum errors in the group of $3\text{cm} < d \leq 5\text{cm}$ diameter. Larger HCCs presented greater necrotic parts inside the tumors, which makes its maximum diameter estimation more difficult by radiologist.

Of interest, the algorithm was able to measure area and volume of the tumors evaluated. This can be an important tool contributing to a better assessment of the tumor in the clinical routine.

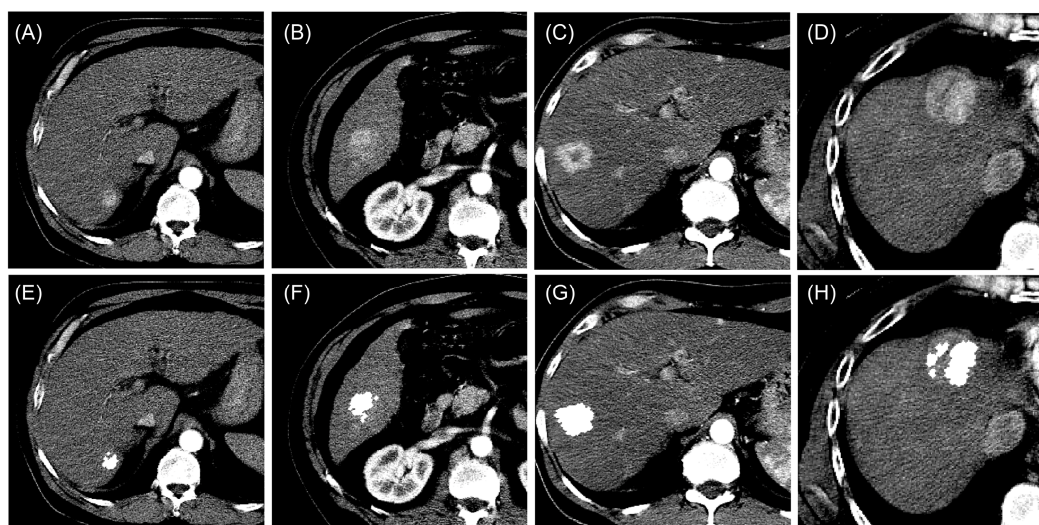

Figure 4. Input images (A-D) with the correspondent output of the algorithm (E-H) in the same column. CT slices were obtained from exams of 4 different patients with HCCs, showing the detected HCCs (highlighted region) in the output images.

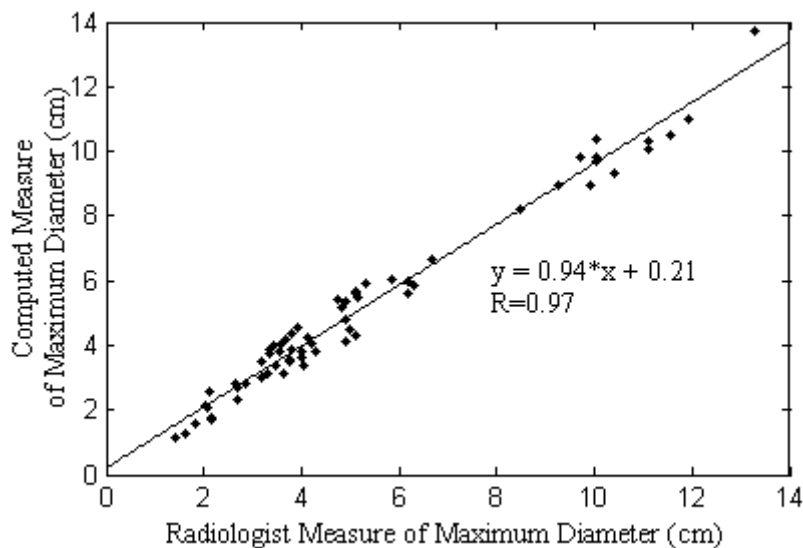

Figure 5. Comparison between the maximum diameters determined by radiologist and by the algorithm. Diameter evaluated by radiologist versus diameter evaluated by the algorithm linear fit obtained an R-square of 0.97 and t-student test presented a p of 0.13, not indicating difference significant.

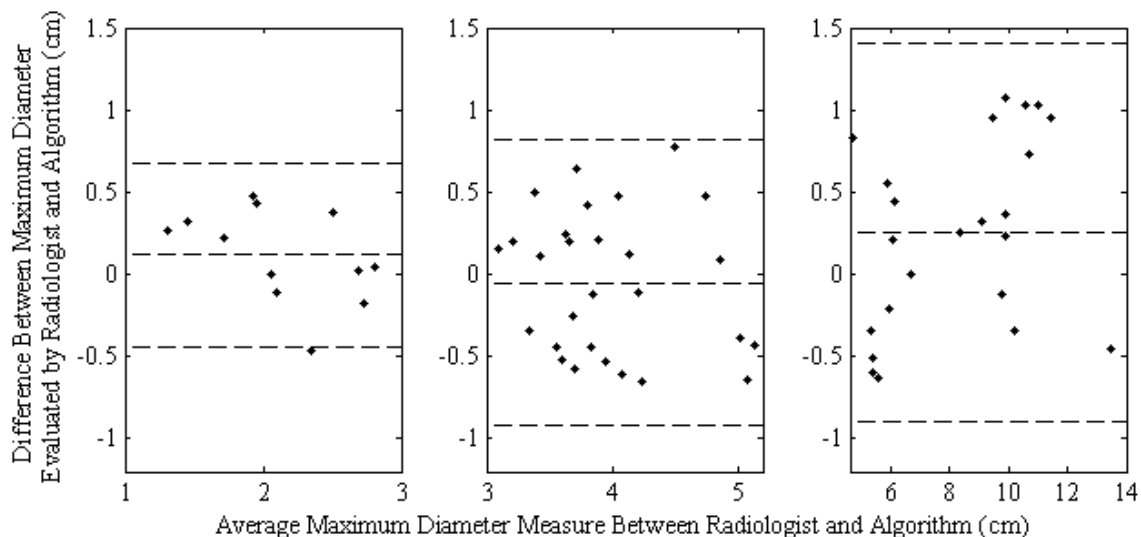

Figure 6. Bland-Altman plots of the nodules equal or less than 3cm in HCC diameter (A), nodules between 3 and 5cm in HCC diameter (B) diameters above 5cm measured by the radiologist (C). The central lines corresponds to the mean value of deviations. The upper and lower lines depict the limits of 2 SDs.

4. CONCLUSIONS

Due to the relevance of the tumor size to choose the best treatment for each patient with HCC lesions in the liver, the maximum diameter of the HCC lesions should be considered as a measurement that requires other resent complementary measurement methods. When the tumor maximum diameter is close to the limits established for the OLT inclusion criteria and there was not tumor spread outside the liver, TACE is one of the most treatment modality used to reduce HCC lesions, but the evaluation of contrast-enhanced exams after TACE procedures can be difficult because the lesions tend to be many necrotic areas within the tumor tissue. Since there are strict criteria used to indicate which treatment

must be performed to patients with HCC and the most used criteria are based on the tumor size, a non-subjective evaluation is an important tool to be considered in this case.

Currently, the new concept of tumor viable tissue is coming to improve the assessment of HCC lesions, especially after TACE procedures. Some studies showed that mRECIST and EASL criteria are suitable to evaluate these tumors, being now considered more adequate than the previous WHO and RECIST. They are more closely correlated to clinical endpoints [30] and are easier to use. However, they can lead to variations in the evaluations obtained from different radiologists, whom are not able to calculate the viable tumor area.

The analysis of the viable tumor area can be very important after TACE, discriminating the lesions that really respond after the procedure. TACE often lead to coagulative necrotic lesions in the central area of HCC tumors, and it can be difficult to be measured using only the current criteria [30]. For instance, a tumor of 5cm with a necrotic are of 1 cm in the central area is different of a tumor of the same size with a central necrotic area of 4cm, but both have the same maximum diameter according to the current criteria, that take into account the longest measure of viable tumor tissue and not the necrotic area. On the other hand, the analysis of the viable tumor area can show the difference in these two tumors after a TACE procedure because it calculates the area of viable tumor in each lesion. Additionally, it can be used to compare the efficacy of TACE procedures using different chemotherapeutic agents or of each hemodynamic service.

Therefore, a single dimension does not take into account the viable area of a given tumor, and better evaluation methods are needed to avoid misinterpretations about each nodule found at the contrast-enhanced exam. In this study, we have presented a novel method to measure contrast-enhanced HCC nodules in liver CT exams. Our method was able to distinguish the normal liver tissue from the cancer, by using wavelets base to determine accurately the tumors' limits. This image treatment plays an important role in the lesions characterization, properly measuring the size of HCC nodules. The algorithm was able to measure small-sized tumors with great accuracy. The precision is gradually decreasing for large-sized lesions (diameter > 5 cm), but still with enough precision to apply the used treatment criteria.

Our results confirm the findings of previous studies, suggesting that the maximum diameter should not be used alone to represent the tumor size. Many HCC tumors are noncircular lesions and may be only approximated by an ellipse, as described by Jensen et al. [31]. Based on these findings, patients with different tumors' shapes can be misevaluated if only the maximum diameter would be used to classify the disease according to the mRECIST criteria. Therefore, the HCC tumors evaluation can be improved if the total viable tumor area could be analyzed, especially for tumors submitted to TACE procedures, which often have coagulative necrotic areas inside of them. This kind of evaluation of the local response after TACE could lead to a more detailed comparison between the local response and the clinical end points, but it needs to be evaluated in further studies. The trend to major difference for lesions >5cm may be associated with necrosis caused by TACE, leading radiologists to overestimate lesions. For the moment, the algorithm presented in our study can be very useful to analyze the viable tumor area without subjective measurements and assist in the final decision clinic.

REFERENCES

- [1] Ferlay J, Bray F, Pisani P et al., [GLOBOCAN 2000: cancer incidence, mortality and prevalence worldwide, version 1.0. International Agency for Research on Cancer CancerBase no. 5] IARC Press, Lyon, France(2001).
- [2] H. B. El-Serag, and J. A. Davila, "Surveillance for hepatocellular carcinoma: in whom and how?," *Therap Adv Gastroenterol*, 4(1), 5-10 (2011).
- [3] J. M. Llovet, C. Bru, and J. Bruix, "Prognosis of hepatocellular carcinoma: the BCLC staging classification," *Semin Liver Dis*, 19(3), 329-38 (1999).
- [4] H. B. El-Serag, "Hepatocellular carcinoma," *N Engl J Med*, 365(12), 1118-27 (2011).
- [5] W. Y. Lau, "Management of hepatocellular carcinoma," *J R Coll Surg Edinb*, 47(1), 389-99 (2002).
- [6] V. Mazzaferro, E. Regalia, R. Doci et al., "Liver transplantation for the treatment of small hepatocellular carcinomas in patients with cirrhosis," *N Engl J Med*, 334(11), 693-9 (1996).
- [7] R. Lencioni, and J. M. Llovet, "Modified RECIST (mRECIST) assessment for hepatocellular carcinoma," *Semin Liver Dis*, 30(1), 52-60 (2010).
- [8] Y. Sato, H. Watanabe, M. Sone et al., "Tumor response evaluation criteria for HCC (hepatocellular carcinoma) treated using TACE (transcatheter arterial chemoembolization): RECIST (response evaluation criteria in solid tumors) version 1.1 and mRECIST (modified RECIST): JIVROSG-0602," *Ups J Med Sci*, 118(1), 16-22 (2013).

- [9] C. T. Lin, K. F. Hsu, T. W. Chen et al., "Comparing hepatic resection and transarterial chemoembolization for Barcelona Clinic Liver Cancer (BCLC) stage B hepatocellular carcinoma: change for treatment of choice?," *World J Surg*, 34(9), 2155-61 (2010).
- [10] S. Mallat, [A wavelet Tour of Signal Processing] Academic Press, New York(1999).
- [11] M. Alvarez, D. R. Pina, J. R. Miranda et al., "Application of wavelets to the evaluation of phantom images for mammography quality control," *Phys Med Biol*, 57(21), 7177-90 (2012).
- [12] M. Shidahara, C. Tsoumpas, C. J. McGinnity et al., "Wavelet-based resolution recovery using an anatomical prior provides quantitative recovery for human population phantom PET [(1)(1)C]raclopride data," *Phys Med Biol*, 57(10), 3107-22 (2012).
- [13] S. Mallat, "Applied mathematics meets signal processing," *Challenges for the 21st Century*, 138-161 (2000).
- [14] R. C. Gonzalez, and R. E. Woods, [Digital Image Processing] Prentice Hall, Upper Saddle River, NJ(2002).
- [15] A. C. Bovik, [Handbook of Image and Video Processing], Academic Press(2000).
- [16] I. Daubechies, "Ondelettes," *Science*, 262(5139), 1589-91 (1993).
- [17] K. T. Bae, M. L. Giger, C. T. Chen et al., "Automatic segmentation of liver structure in CT images," *Med Phys*, 20(1), 71-8 (1993).
- [18] K. Markwardt, [Wavelet analysis and frequency band decompositions], Weimar, Germany(2006).
- [19] I. Daubechies, E. Roussos, S. Takerkart et al., "Independent component analysis for brain fMRI does not select for independence," *Proc Natl Acad Sci U S A*, 106(26), 10415-22 (2009).
- [20] S. Alzubi, N. Islam, and M. Abbod, "Multiresolution analysis using wavelet, ridgelet, and curvelet transforms for medical image segmentation," *Int J Biomed Imaging*, 2011, 136034 (2011).
- [21] Y. T. Chen, and D. C. Tseng, "Wavelet-based medical image compression with adaptive prediction," *Comput Med Imaging Graph*, 31(1), 1-8 (2007).
- [22] S. Dandapat, J. Xu, O. Chutatape et al., "Wavelet transform domain data embedding in a medical image," *Conf Proc IEEE Eng Med Biol Soc*, 2, 1541-4 (2004).
- [23] Q. Guihong, Z. Dali, and Y. Pingfan, "Medical image fusion by wavelet transform modulus maxima," *Opt Express*, 9(4), 184-90 (2001).
- [24] W. Hou, X. Wu, and C. Peng, "[An algorithm of a wavelet-based medical image quantization]," *Sheng Wu Yi Xue Gong Cheng Xue Za Zhi*, 19(4), 657-9, 675 (2002).
- [25] C. J. Landin, M. M. Reyes, A. S. Martin et al., "Medical image processing using novel wavelet filters based on atomic functions: optimal medical image compression," *Adv Exp Med Biol*, 696, 497-504 (2011).
- [26] H. Liu, Z. Chen, X. Chen et al., "Multiresolution medical image segmentation based on wavelet transform," *Conf Proc IEEE Eng Med Biol Soc*, 4, 3418-21 (2005).
- [27] P. Korfiatis, S. Skiadopoulos, P. Sakellaropoulos et al., "Combining 2D wavelet edge highlighting and 3D thresholding for lung segmentation in thin-slice CT," *Br J Radiol*, 80(960), 996-1004 (2007).
- [28] R. C. Gonzalez, R. E. Woods, and S. L. Eddins, [Digital Image processing using MATLAB] Pearson Prentice Hall, Upper Saddle River, N. J.(2004).
- [29] J. M. Bland, and D. G. Altman, "Statistical methods for assessing agreement between two methods of clinical measurement," *Lancet*, 1(8476), 307-10 (1986).
- [30] E. S. Jung, J. H. Kim, E. L. Yoon et al., "Comparison of the methods for tumor response assessment in patients with hepatocellular carcinoma undergoing transarterial chemoembolization," *J Hepatol*, 58(6), 1181-7 (2013).
- [31] M. M. Jensen, J. T. Jorgensen, T. Binderup et al., "Tumor volume in subcutaneous mouse xenografts measured by microCT is more accurate and reproducible than determined by 18F-FDG-microPET or external caliper," *BMC Med Imaging*, 8, 16 (2008).