

AN OXYURID NEMATODE IDENTIFIED IN A PET CHINCHILLA (*CHINCHILLA LANIGERA*)

Daniel Fontana Ferreira Cardia, DVM, MSc, PhD, Lucilene Granuzzio Camossi, DVM, MSc, PhD, Estevam Guilherme Lux Hoppe, DVM, MSc, PhD, and Katia Denise Saraiva Bresciani, DVM, MSc, PhD

Abstract

Chinchillas are popular as pets; however, very few veterinary references describe helminth parasites in these animals. This report describes an adult female pet chinchilla (*Chinchilla lanigera*) that presented with a 1-week duration of intense perianal itching. An anal tape test was performed and microscopic examination of the sample revealed the presence of a thick walled, transparent, oval, laterally asymmetric embryonated egg, which was morphologically identified as belonging to the superfamily Oxyuroidea. Copyright 2016 Elsevier Inc. All rights reserved.

Key words: nematoda; oxyuroidea; chinchilla; *Chinchilla lanigera*; rodentia

The chinchilla (*Chinchilla lanigera*) is a small mammal from the order Rodentia and family Chinchillidae and is native to the Andes mountain range in South America.¹ These animals were hunted intensively for their soft dense fur,² causing the species to become critically endangered.³ In the 1920s, efforts were initiated to propagate these rodents in captivity, for commercial purposes, by the fur industry.⁴ Chinchillas are also used as laboratory animals in scientific studies.

Although chinchillas continue to gain popularity as household pets,⁵ few studies have focused on the gastrointestinal parasites that affect this species. Moreover, there is a paucity of reports regarding pet chinchilla diseases in general.⁶

In studies involving commercially bred groups of chinchillas, the identified causative agents of intestinal parasitic disorders were protozoans of the genera *Giardia*⁷⁻¹¹ and *Cryptosporidium*.^{12,13} In another study, *Eimeria chinchilla* was noted in 8.3% of pet chinchillas.¹⁴ The parasite *Sarcocystis* spp. was identified in the liver of a pet chinchilla, although no overt clinical disease signs were reported.¹⁵ The presence of *Trichomonas* spp. has been reported in laboratory chinchillas.¹⁶

Gastrointestinal helminth infections in chinchillas are rarely reported, and there are no

epidemiological studies that describe the gastrointestinal helminth fauna of these mammals in the wild. Commercial breeders in Ontario, Canada reported the nematode *Baylisascaris procyonis*.¹⁷ A coenurus of *Taenia* spp. was identified in an orbital cyst removed from a captive-bred chinchilla in California, USA.¹⁸ Another cestode parasite, *Taenia crassiceps*, was identified in a chinchilla living in an animal shelter,¹⁹ whereas a 2.1% prevalence of the tapeworm parasite *Hymenolepis nana* was reported in pet chinchillas in China.¹⁴ *Echinococcus multilocularis* was described through the identification and histologic examination of cysts in the liver of a pet chinchilla.²⁰ *Haemonchus contortus*, *Trichostrongylus colubriformis*, and *Ostertagia ostertagi* infections diagnosed in

From the Faculty of Veterinary Medicine, University of Rio Preto (UNIRP), São José do Rio Preto, São Paulo, Brazil; the Department of Production and Animal Health, Univ. Estadual Paulista (FMVA—UNESP), Araçatuba, São Paulo, Brazil; and the Department of Preventive Veterinary Medicine and Animal Reproduction, Univ. Estadual Paulista (FCAV—UNESP), Jaboticabal, São Paulo, Brazil.

Address correspondence to: Daniel Fontana Ferreira Cardia, Faculty of Veterinary Medicine, University of Rio Preto (UNIRP), São José do Rio Preto, São Paulo 15025-400, Brazil. E-mail address: danielcardia@hotmail.com

© 2016 Elsevier Inc. All rights reserved.

1557-5063/16/2101-\$30.00

<http://dx.doi.org/10.1053/j.jepm.2016.06.006>

chinchillas were attributed to the accidental ingestion of contaminated forage.^{21,22}

The superfamily Oxyuroidea, phylum Nematoda, is represented by small worms that live in the lumen of the large intestine of humans and animals, which acquire these parasites by ingesting egg-contaminated food and/or water.²³ In Brazil, approximately 31 different species of Oxyuroidea can infest mammals; the most frequently parasitized by this superfamily of parasites belong to the order Rodentia, with 17 known affected species.^{24,25} The main clinical effect of Oxyuroidea infection is severe perianal itching, caused by the movement of the females during oviposition and also by the egg attachment glue, which is extremely irritating to the host's skin.²⁶ This report describes the occurrence of an oxyurid nematode identified by parasitological examination in a female pet *C. lanigera* in Brazil.

CASE DESCRIPTION

A 4-year-old pet female chinchilla presented with a 1-week duration of intense perianal itching and was reported rubbing her posterior vigorously against the floor of the enclosure. The animal's diet included commercial pellets purchased in bulk, raisins, grass hay, and bottled mineral water. The chinchilla was maintained as a single pet indoors and had no contact with other animals.

A Graham swab (also known as the anal tape test) was performed; this test is widely used for the diagnosis of Oxyuroidea parasites in both humans and animals.²⁷ A cellophane tape is placed against the animal's perianal area (Fig. 1) and then fixed onto a glass slide (Fig. 2). This procedure was repeated several times, after which the slides were examined under a microscope equipped with an ocular micrometer.

One specimen demonstrated the presence of an embryonated egg that was thick walled,

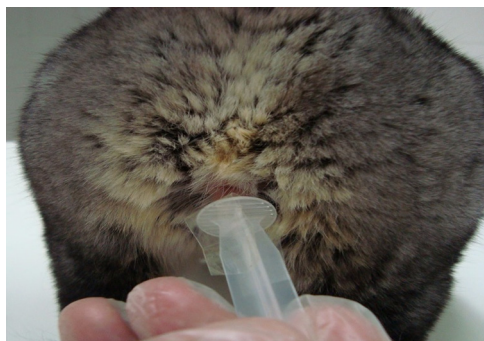

FIGURE 1. Anal tape test performed in a conscious chinchilla.



FIGURE 2. Cellophane test is fixed onto a glass slide for microscopic evaluation.

transparent, oval, of lateral asymmetry, and approximately 70 μm in length and 40 μm in width. Findings were typical of the superfamily Oxyuroidea (Fig. 3). Further speciation of the single ova was not possible.

The chinchilla was treated with an oral dose of fenbendazole (20 mg/kg, once a day for 5 days, Panacur 10% oral suspension; MSD Saúde Animal, São Paulo, Brazil).²⁸ Fifteen days posttreatment clinical signs had resolved, and repeat testing of the affected area for the presence of Oxyuroidea parasites showed negative results.

DISCUSSION

This report describes pinworm infection in a pet chinchilla. Although the ovum was characterized as superfamily Oxyuroidea, analysis of morphological and biometric parameters were insufficient for further identification. The ovum did not correspond identically to that of other oxyurid species typically found in neotropical rodents. Further identification and characterization would require recovery of adult forms in the large intestine, which was not possible in this pet animal. The source of the infection remains unknown.

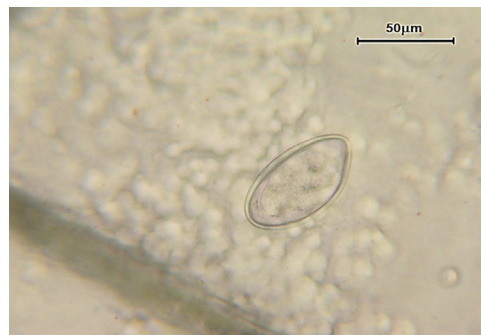

FIGURE 3. Photomicrograph of the egg of the Oxyurid nematode (pinworm) recovered from the perianal area of *C. lanigera* in the anal tape test ($\times 400$ magnification).

ACKNOWLEDGMENTS

The authors wish to thank the editors and anonymous reviewers for their constructive comments and suggestions on this case report.

REFERENCES

1. Spotorno AE, Zuleta CA, Valladares JP, et al: *Chinchilla lanigera*. Mammalian Species, 758; pp 1-9, 2004
2. Linden AR: Criação Comercial de Chinchilas (ed 1). Guaíba, RG: Livraria e Editora Agropecuária Ltda, pp 197, 1999
3. IUCN. International Union for Conservation of Nature Resources. Available in: www.iucnredlist.org; 2010 Accessed March 09, 2015
4. Benson S, Nagel R: Endangered Species (vol 1) Mammals (ed 2). Farmington Hills, MI: The Gale Group Inc/ Thomson Learning Inc, pp 315, 2004
5. Richardson VCG: Diseases of Small Domestic Rodents (ed 2). Oxford, UK: Blackwell Publishing Ltd, pp 272, 2003
6. Mans C, Donnelly TN: Update on diseases of chinchillas. Vet Clin North Am Exot Anim Pract 16:383-406, 2013
7. Fialho CG, Oliveira RG, Teixeira MC, et al: Comparação da infecção por protozoários em chinchila (*Chinchilla lanigera*) de uma criação comercial do município de Viamão RS, Brasil, e de chinchilas no seu habitat natural, Chile. Parasitol Latinoam 63:85-87, 2008
8. Gurgel ACF, Sartori AS, Araújo FAP: Protozoan parasites in captive chinchillas (*Chinchilla lanigera*) raised in the State of Rio Grande do Sul, Brazil. Parasitol Latinoam 60:186-188, 2005
9. Levecke B, Meulemans L, Dalemans T, et al: Mixed *Giardia duodenalis* assemblage A, B, C and E infections in pet chinchillas (*Chinchilla lanigera*) in Flanders (Belgium). Vet Parasitol 177:166-170, 2011
10. Soares RM, Souza SLP, Silveira LH, et al: Genotyping of potentially zoonotic *Giardia duodenalis* from exotic and wild animals kept in captivity in Brazil. Vet Parasitol 180: 344-348, 2011
11. Veronesi F, Piergili Fioretti D, Morganti G, et al: Occurrence of *Giardia duodenalis* infection in chinchillas (*Chinchilla lanigera*) from Italian breeding facilities. Res Vet Sci 93:807-810, 2012
12. Alves JG, Silva AS, Monteiro SG: Primeiro registro de *Cryptosporidium* sp. em *Chinchilla lanigera* no Brasil. Rev FZVA 15:186-190, 2008
13. Yamini B, Raju NR: Gastroenteritis associated with a *Cryptosporidium* sp in a chinchilla. J Am Vet Med Assoc 189:1158-1159, 1986
14. Lv C, Wang H, Qi M, et al: Survey of intestinal parasites in pet *Chinchilla lanigera*. Chin Anim Husb Vet Med 36: 176-177, 2009
15. Rakich PM, Dubey JP, Contarino JK: Acute hepatic sarcocystosis in a chinchilla. J Vet Diagn Invest 4: 484-486, 1992
16. Medeiros VB: Endo and ectoparasites in conventionally maintained rodents laboratory animals. J Surg Clin Res 3: 27-40, 2012
17. Sanford SE: Cerebrospinal nematodiasis caused by *Baylisascaris procyonis* in chinchillas. J Vet Diagn Invest 3: 77-79, 1991
18. Holmberg BJ, Hollingsworth SR, Osofsky A, et al: *Taenia coenurus* in the orbit of a Chinchilla. Vet Ophthalmol 10: 53-59, 2007
19. Basso W, Rütten M, Deplazes P, et al: Generalized *Taenia crassiceps* cysticercosis in a chinchilla (*Chinchilla lanigera*). Vet Parasitol 199:116-120, 2014
20. Staebler S, Steinmetz H, Keller S, et al: First description of natural *Echinococcus multilocularis* infections in chinchilla (*Chinchilla laniger*) and Prevost's squirrel (*Callosciurus prevostii borneoensis*). Parasitol Res 101:1725-1727, 2004
21. Kraft H: *Haemonchus contortus* as the cause of death in a Chinchilla. Kleintier Praxis 5:61, 1960
22. Stampa S, Hobson NK: Control of some internal parasites of chinchillas. J Am Vet Med Assoc 149:929-932, 1966
23. Taylor MA, Coop RL, Wall RL: Parasitologia Veterinária. (ed 3). Rio de Janeiro, RJ: Guanabara Koogan, pp 742, 2010
24. Pinto PM, Knoff M, Gomes DC, Noronha D: Nematodes from mammals in Brazil: An updating. Neotrop Helminthol 5:139-183, 2011
25. Vicente JJ, Rodrigues HO, Gomes DC, et al: Nematódeos do Brasil. Parte V: Nematódeos de mamíferos. Rev Bras Zool 1:1-452, 1997
26. Bowman DD: Parasitologia Veterinária de Georgis (ed 8). Barueri: Manole, 2006
27. Graham CF: A device for the diagnosis of *Enterobius* infection. Am J Trop Med 21:159-161, 1941
28. Cubas ZS, Silva JCR, Catão-Dias JL (eds): Tratado de Animais Selvagens Medicina Veterinária. (ed 1). São Paulo, SP, Roca, pp 2462, 2006